Comprehensive treatment of jaw bone defects caused by complications after COVID-19

Dilnoza T. Bobamurotova, Sitora S. Ruziyeva

PhD, Dentistry and maxillofacial surgery Department, Multidisciplinary Clinic of Tashkent Medical Academy, Tashkent, UzbekistanE-mail: <u>dbobamuratova@mail.ru</u> Assistant lecturer Dentistry and maxillofacial surgery Department, Tashkent Medical Academy, Tashkent, UzbekistanE-mail: <u>dbobamuratova@mail.ru</u>

Abstract: The problem of treatment of purulent-inflammatory diseases of the maxillofacial region is relevant both for dentists in clinics and maxillofacial surgeons in hospitals. As a result of not treating purulent inflammatory diseases on time, serious complications such as sepsis, mediastinitis, cavernous sinus thrombosis, and the development of atypical and severely developing phlegm on spreading in several cellular spaces at the same time were observed.: Research and development of orthopedic constructs to help patients restore jawbone function for comprehensive treatment of jawbone defects resulting from post-COVID-19 complications.

Key words: mediastinitis, hematogenous way, acrylic plastic, mycolic microflora, rhino-orbitocerebral mucormycosis.

Introduction: From the beginning of 2020, the new coronavirus infection (COVID-19) began to spread rapidly in Asia, America, and Europe. The first outbreak of COVID-19 occurred in Wuhan, People's Republic of China, in December 2019. On February 11, 2020, the International Committee on Taxonomy of Viruses gave an official name to the infectious agent - SARS-CoV-2. On February 11, 2020, the World Health Organization gave an official name to a new infectious disease - COVID-19 ("Coronavirus Disease 2019"). The new disease has set new tasks for all medical workers related to prevention, rapid diagnosis and medical care for patients. Information about the epidemiology, etiology, pathogenesis, clinical and laboratory diagnosis, as well as prevention and treatment of this disease is expanding and being studied. In patients with COVID-19 who require surgical intervention, purulent inflammatory diseases of the maxillofacial area and neck have a specific origin, and as a result, the treatment of changes in the middle and lower areas of the face is relevant for us. The spread of inflammation can be through the fascial spaces or through the hematogenous way.

As the number of COVID-19 cases around the world rises, so too does the rate of complications. This disease causes severe complications in the maxillofacial region, namely osteomyelitis or osteonecrosis of the jaw, thrombosis of the

TECHNICAL SCIENCE RESEARCH IN UZBEKISTAN

ISSN (E): 2992-9148 ResearchBib Impact Factor: 9.576 / 2023 VOLUME-1, ISSUE-5

cavernous sinuses, rhino-orbitocerebral mucormycosis, loss of vision, neurological complications leading to disability and death of people.

Materials and methods:

- 1.Patients being treated in the Department of Maxillofacial Surgery of TMA.
- 2. Dentures made of acrylic plastic.
- 3. Microbiological.
- 4. Laboratory analyses.
- 5. Clinical methods.

Result:

1. To study the distribution of purulent-necrotic lesions in the face area in patients infected with COVID-19.

2. Evaluation of the specificity of purulent-necrotic wounds in the face in patients with COVID-19.

3. Development of orthopedic structures for necessary patients after surgical treatment of purulent-necrotic wounds in the face of patients infected with COVID-19.

Development of new orthopedic constructions for the treatment of jaw bone defects caused by complications after COVID-19.

Surgical treatment method was used in 16 patients. Conservative treatment method was used in 2 patients.

- 1. Opening phlegmons of soft tissue of the face 7
- 2. Gymorotomy necroectomy 9
- 3. Gymorotomy, necroectomy, FESS-3
- 4. FESS- 5
- 5. Pathomorphological examination of 18 patients was conducted.

INFLUENCING THE DEVELOPMENT OF CAVERNOUS

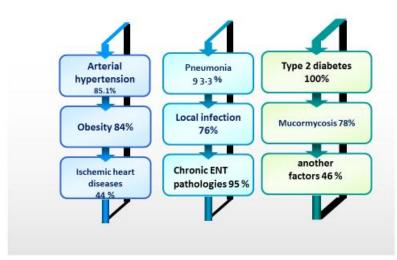

Conclusion: The implementation of the research results in diagnostic, preventive and clinical medicine will allow to determine the optimal medical tactics for the treatment of purulent-necrotic wounds of the face in patients with COVID-19, which will meet practical health care needs. The proposed concept allows patients with purulent-necrotic facial ulcers with COVID-19 to improve chewing and speech functions in patients after surgical procedures.

Purulent-necrotic process of the face-jaw area observed among patients with COVID-19 occurs in the middle and upper 1/3 of the face. These processes are formed on the basis of aseptic necrosis on the basis of bacterial and mycolic microflora in the nasal cavities, the bone skeleton and soft tissue in the middle and upper 1/3 of the face. Among patients, this pathological condition is observed in 35% of cases among those with complications;

Purulent-necrotic wounds on the face of patients infected with COVID-19, morphological changes in the mucous membrane of the face-jaw, nasal mucosa, and the nasal mucosa are represented by the process of fungal damage. The processes are based on purulent necrotic process due to violation of blood aggregation and rheology in the blood vessels and aseptic necrosis in the tissue, which in turn causes the process to take a long time. With the presence of an inflammatory element, systemic vasculitis and necrosis, and in other cases, with a large secretion of mucous secretion, which leads to the development of persistent hypoxia with a violation of natural breathing

References:

1. Landaeta-Quinones CG, Hernandez N, Zarroug NK. Computer-Assisted Surgery: Applications in Dentistry and Oral and Maxillofacial Surgery. Dent Clin North Am. 2018 Jul;62(3):403-420. doi: 10.1016/j.cden.2018.03.009. PMID: 29903558.

2. Cortellini P. Minimally invasive surgical techniques in periodontal regeneration. J Evid Based Dent Pract. 2012 Sep;12(3 Suppl):89-100. doi: 10.1016/S1532-3382(12)70021-0. PMID: 23040341.

3. Dalli M, Çolak H, Mustafa Hamidi M. Minimal intervention concept: a new paradigm for operative dentistry. J Investig Clin Dent. 2012 Aug;3(3):167-75. doi: 10.1111/j.2041-1626.2012.00117. x. Epub 2012 Feb 8. PMID: 22318776.

4. Tannyhill RJ 3rd. Development of Competencies in Oral and Maxillofacial Surgery Training. Oral Maxillofac Surg Clin North Am. 2022 Nov;34(4):505-513. doi: 10.1016/j.coms.2022.03.012. Epub 2022 Oct 9. PMID: 36224079.

5. Bin-Shuwaish MS. Effects and Effectiveness of Cavity Disinfectants in Operative Dentistry: A Literature Review. J Contemp Dent Pract. 2016 Oct 1;17(10):867-879. doi: 10.5005/jp-journals-10024-1946. PMID: 27794161.

6. Иноятов А. Ш. и др. Особенности клинических проявлений COVID-19 в ротовой полости //Интегративная стоматология и челюстно-лицевая хирургия. – 2022. – Т. 1. – №. 2. – С. 37-39.

7. Khabilov N. L., Shzaripov S. S., Sh I. A. Comparative analysis of the functional state of the microcirculation of the prosthetic bed in patients with complete adentia after Covid-19 disease //Eurasian Medical Research Periodical. - 2022. - T. 15. - C. 56-60

8. Хабилов Н. Л. и др. ГОСПИТАЛ ОРТОПЕДИК СТОМАТОЛОГИЯ КАФЕДРАСИ ЙИЛ ДАВОМИДА НАШР ЭТИЛГАН ТЕЗИСЛАР ХИСОБОТИ //Conferences. – 2023. – С. 114-118.

9. Ruziyeva, S. S. (2023). COMPARATIVE CHARACTERISTICS OF METHODS FOR CONSTRUCTING COMPLETE REMOVABLE DENTURE. B INTERNATIONAL BULLETIN OF MEDICAL SCIENCES AND CLINICAL RESEARCH (Т. 3, Выпуск 10, сс. 125–127).

10. Dadabaeva, M., Khabilov, N., Mun, T., Tillakhujaeva, D., & Normurodova, R. (2023). RESULTS OF THE CLINICAL AND MICROBIOLOGICAL EFFECTIVENESS OF THE USE OF THE ANTISEPTIC DRUG FARGALS AND 1% BENZKETOZONE IN PATIENTS WITH TYPE 2 DIABETES MELLITUS WITH REMOVABLE ORTHOPEDIC STRUCTURES. B INTERNATIONAL BULLETIN OF MEDICAL SCIENCES AND CLINICAL RESEARCH (T. 3, Выпуск 10, сс. 120–124).

11. Ruziyeva Sitora Saparovna. (2023). DIAGNOSING ODONTOGENIC SINUSITIS OF ENDODONTIC ORIGIN. *Web of Medicine: Journal of Medicine, Practice and Nursing*, 1(9), 9–12.

12. Ruziyeva Sitora Saparovna. (2023). PREVENTION AND TREATMENT OF PARADONTITIS IN CHILDREN. Best Journal of Innovation in Science, Research and Development, 449–451.

13. Boymuradov S. A. et al. Complications of COVID-19 in the maxillofacial region: Clinical case and review of the literature //Advances in Oral and Maxillofacial Surgery. -2021. - T. 3. - C. 100091.

14. Bobamuratova D. et al. Clinical analysis of complications of cavernous sinus thrombosis in COVID-19 patients //Journal of the Neurological Sciences. - 2021. - T. 429.

15. Bobamuratova D. T. et al. Impact of COVID-19 disease and its treatment on the development of maxillofacial complications //Advances in Oral and Maxillofacial Surgery. -2021. - T. 4. - C. 100169.

16. Boymuradov S. A. et al. Aspects of maxillar osteomyelitis in patients who had COVID-19 in Uzbekistan //Advances in Oral and Maxillofacial Surgery. -2021. - T. 3. - C. 100106.

17. Bobamuratova D. et al. Diagnosis of thrombosis of cerebral vessels and venous sinuses in patients with maxillofacial complications after COVID-19 //Journal of the Neurological Sciences. -2021. - T.429.

18. Bobamuratova D., Bobomuratov T., Akramova D. Development of osteomyelitis after COVID 19 in patients with vascular parkinsonism //Parkinsonism & Related Disorders. – 2023. – T. 113.

